

BIOL 2401 Unit 3 Lab

Skeletal Muscles of Upper & Lower Extremities Study Guide

Use this study guide to review the skeletal muscles and connective tissues of the upper & lower extremities for Lab Exam 3

Information in this study guide corresponds to multiple sections on the lab-exam review

Skeletal Muscles of Upper Extremities

Anterior view (right) & posterior view (left) of left arm model shown



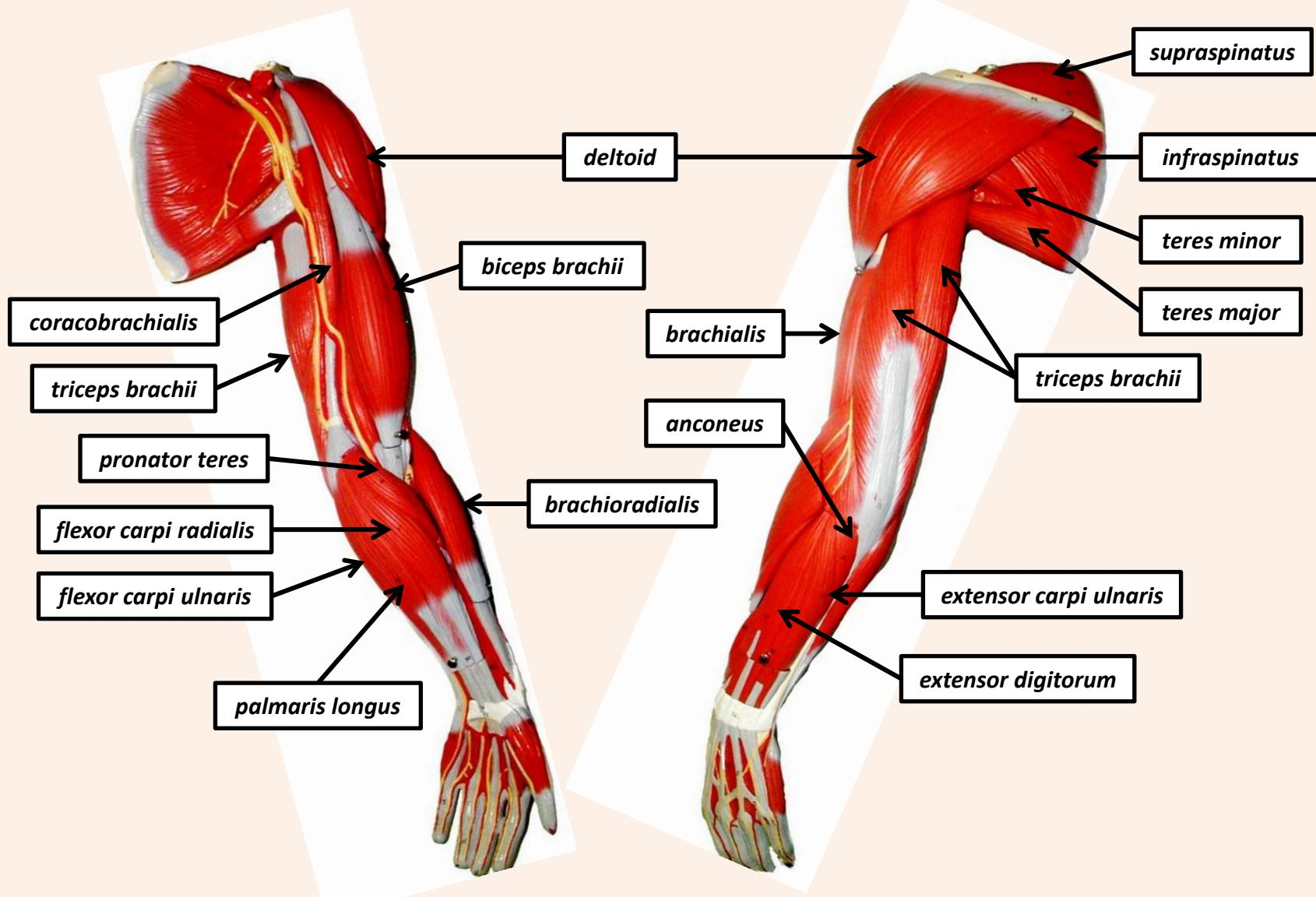

Skeletal Muscles of Upper Extremities

Anterior view of upper left arm model shown



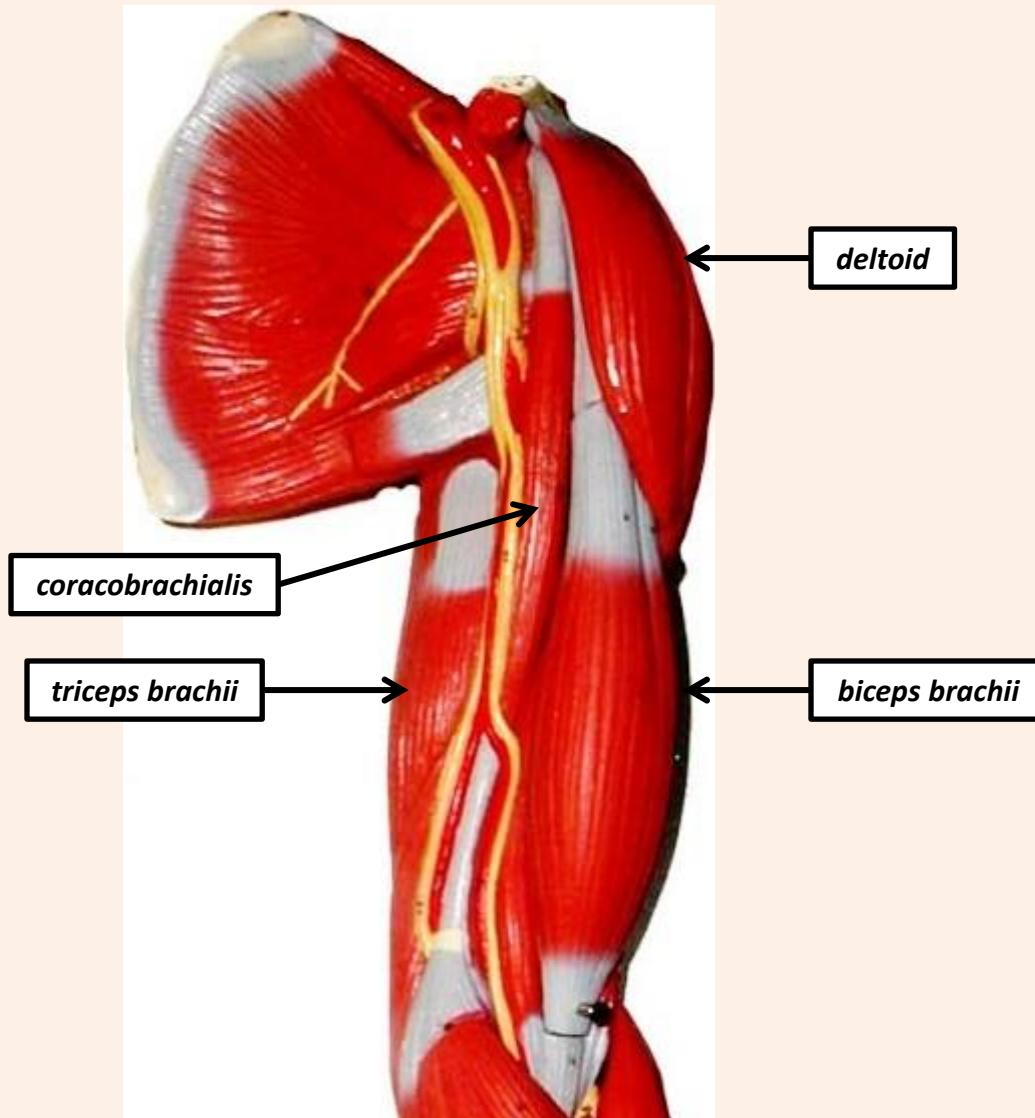

Skeletal Muscles of Upper Extremities

Posterior view of upper left arm model shown



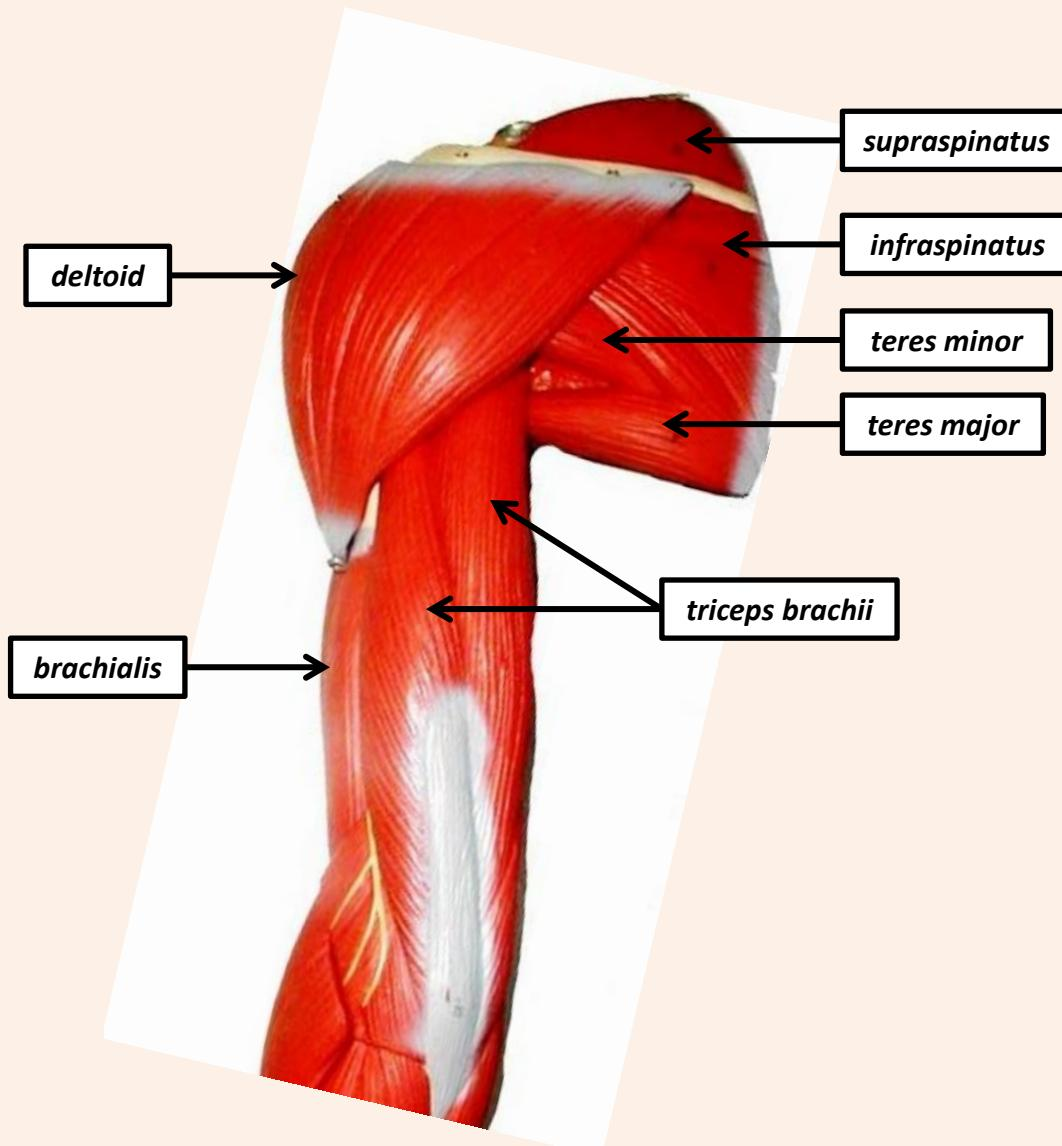

Skeletal Muscles of Upper Extremities

Anterior view of lower left arm model shown



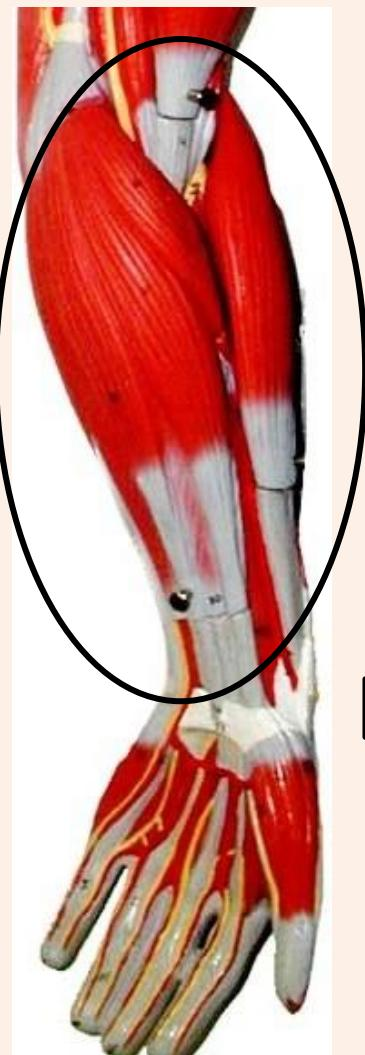

Skeletal Muscles of Upper Extremities

Posterior view of lower left arm model shown



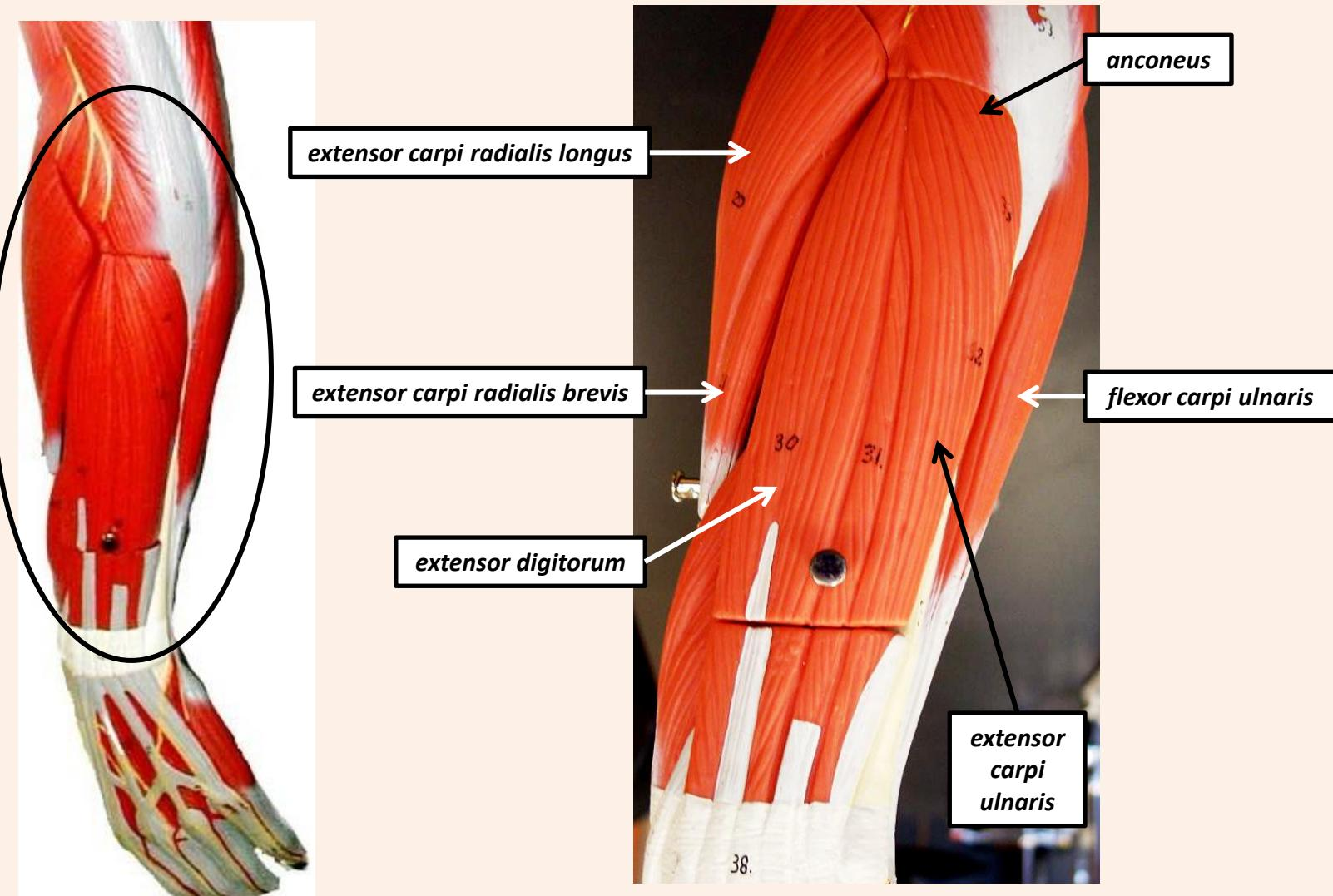

Skeletal Muscles of Upper Extremities

Posterior view of left arm model (right) & anterior view of left hand model (left) shown



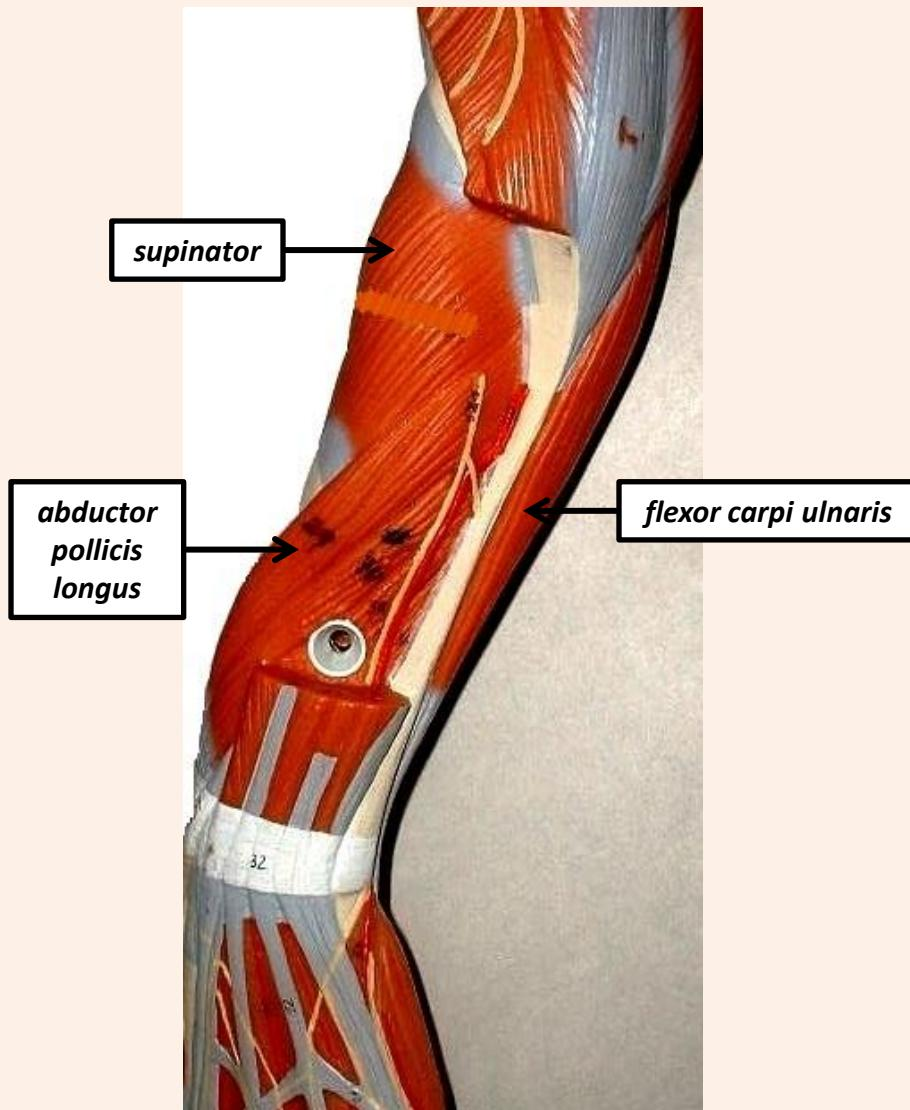

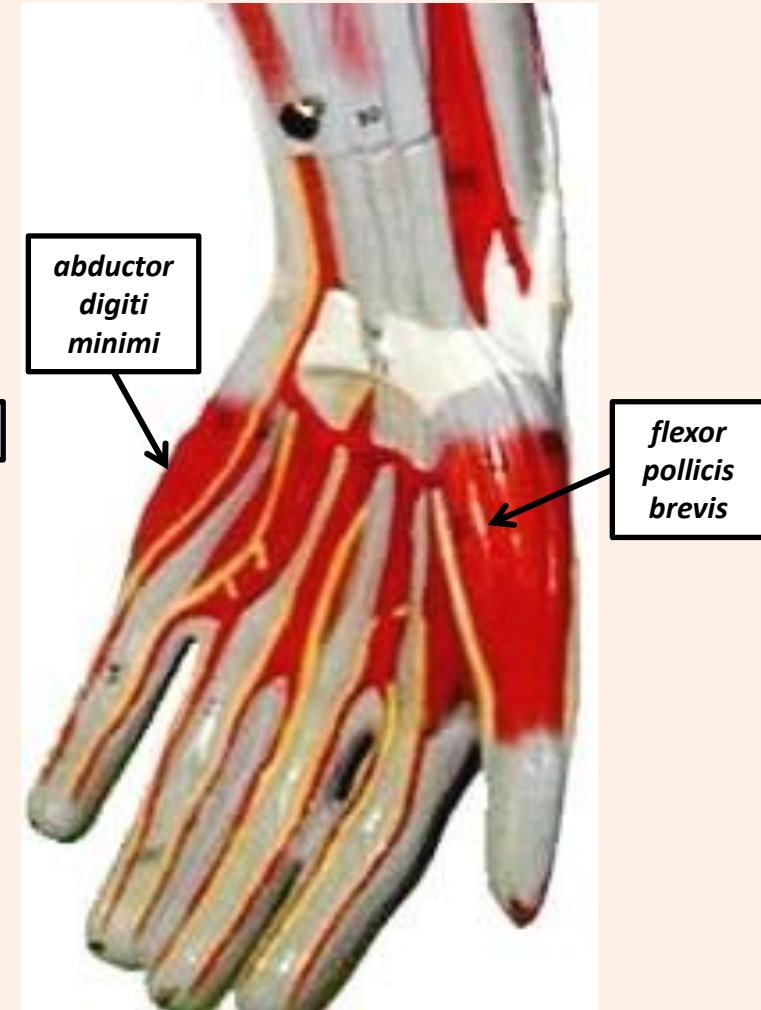

Skeletal Muscles of Lower Extremities

Multiple views of left leg model shown

anterior view



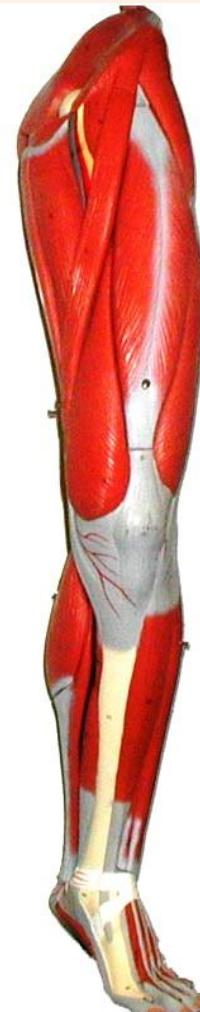

lateral view



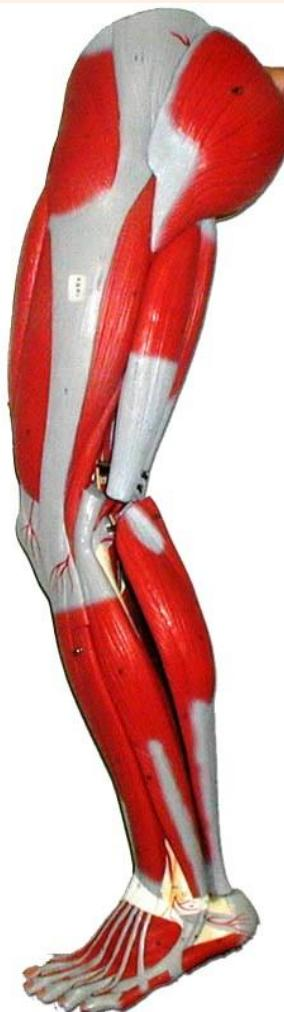

medial view

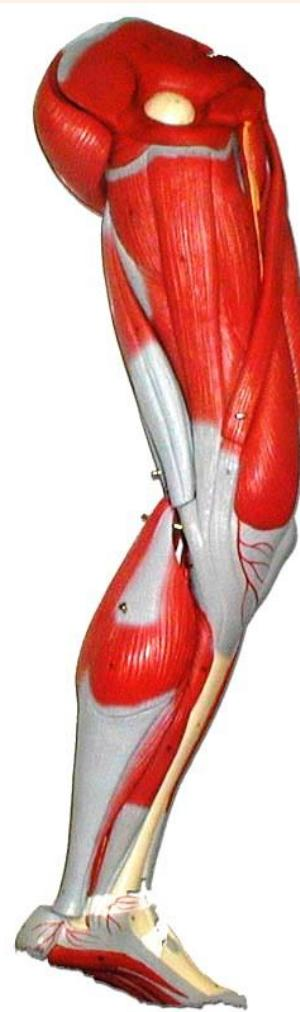

posterior view



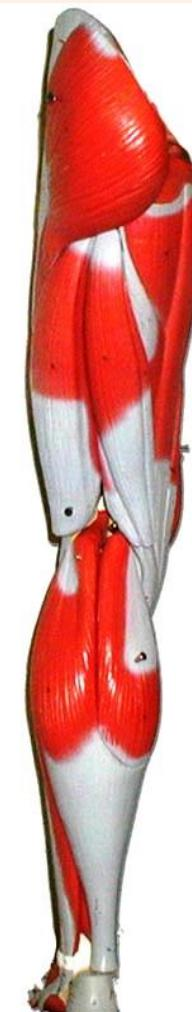

Skeletal Muscles of Lower Extremities

Anterior view of upper left leg model shown



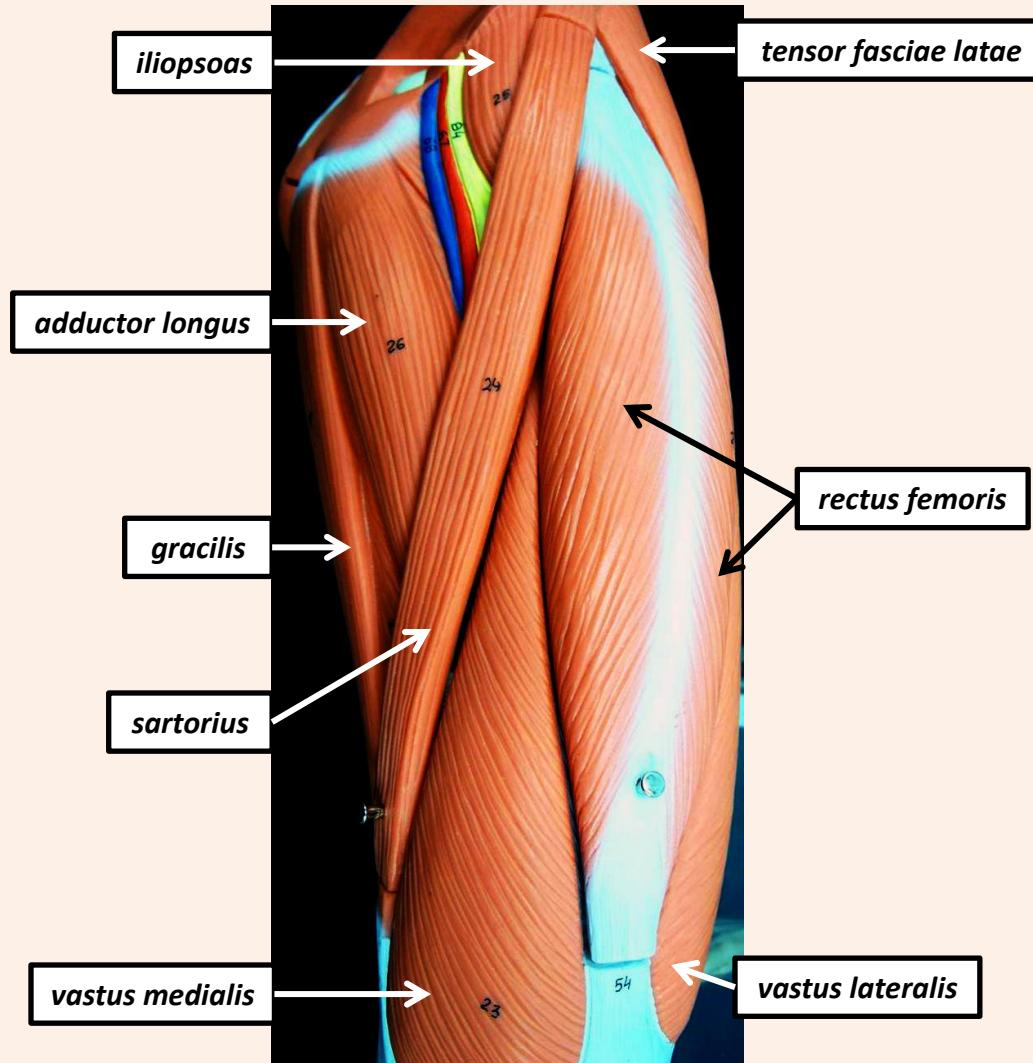

Skeletal Muscles of Lower Extremities

Medial view of upper left leg model shown



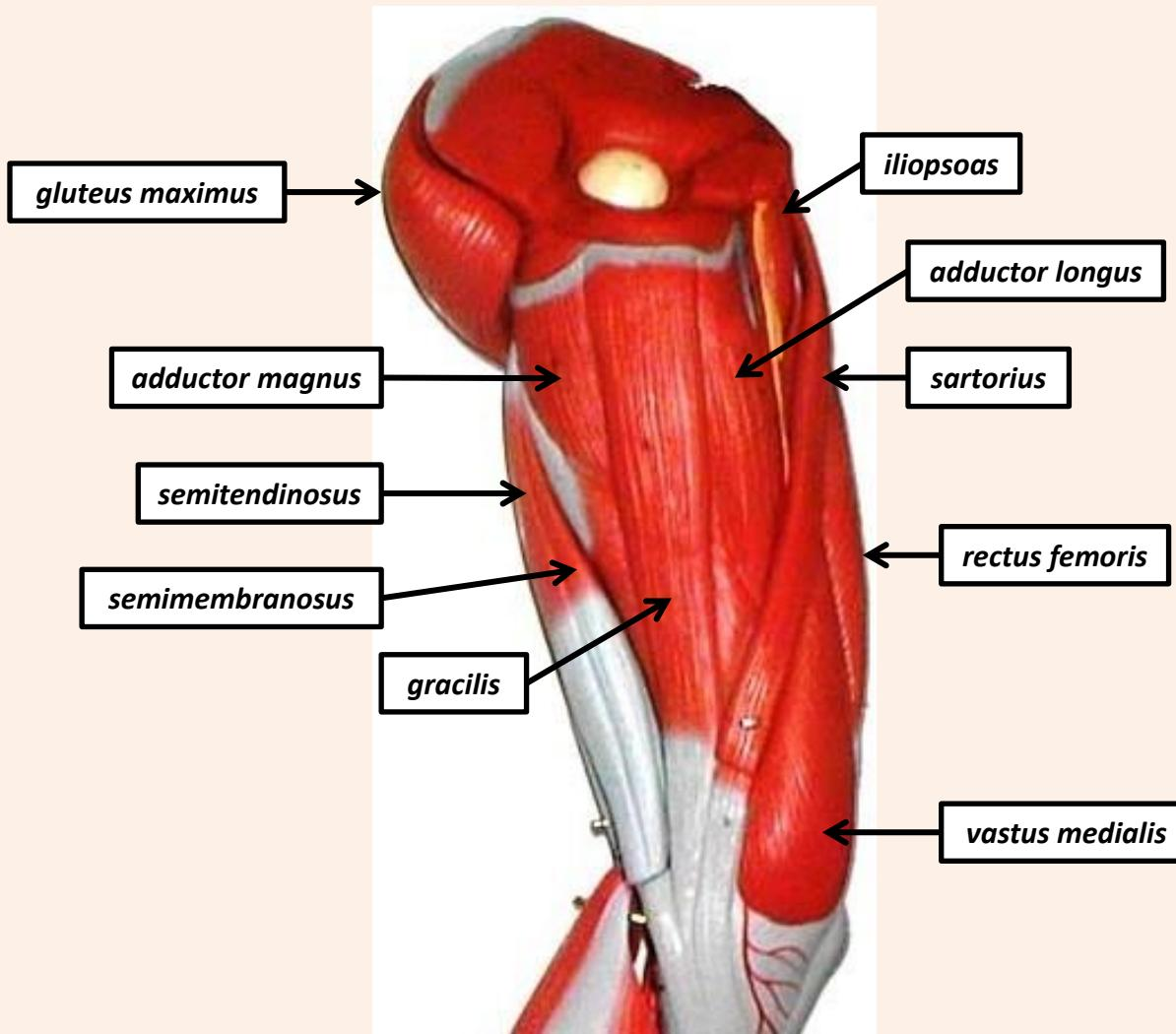

Skeletal Muscles of Lower Extremities

Lateral view of upper left leg model shown



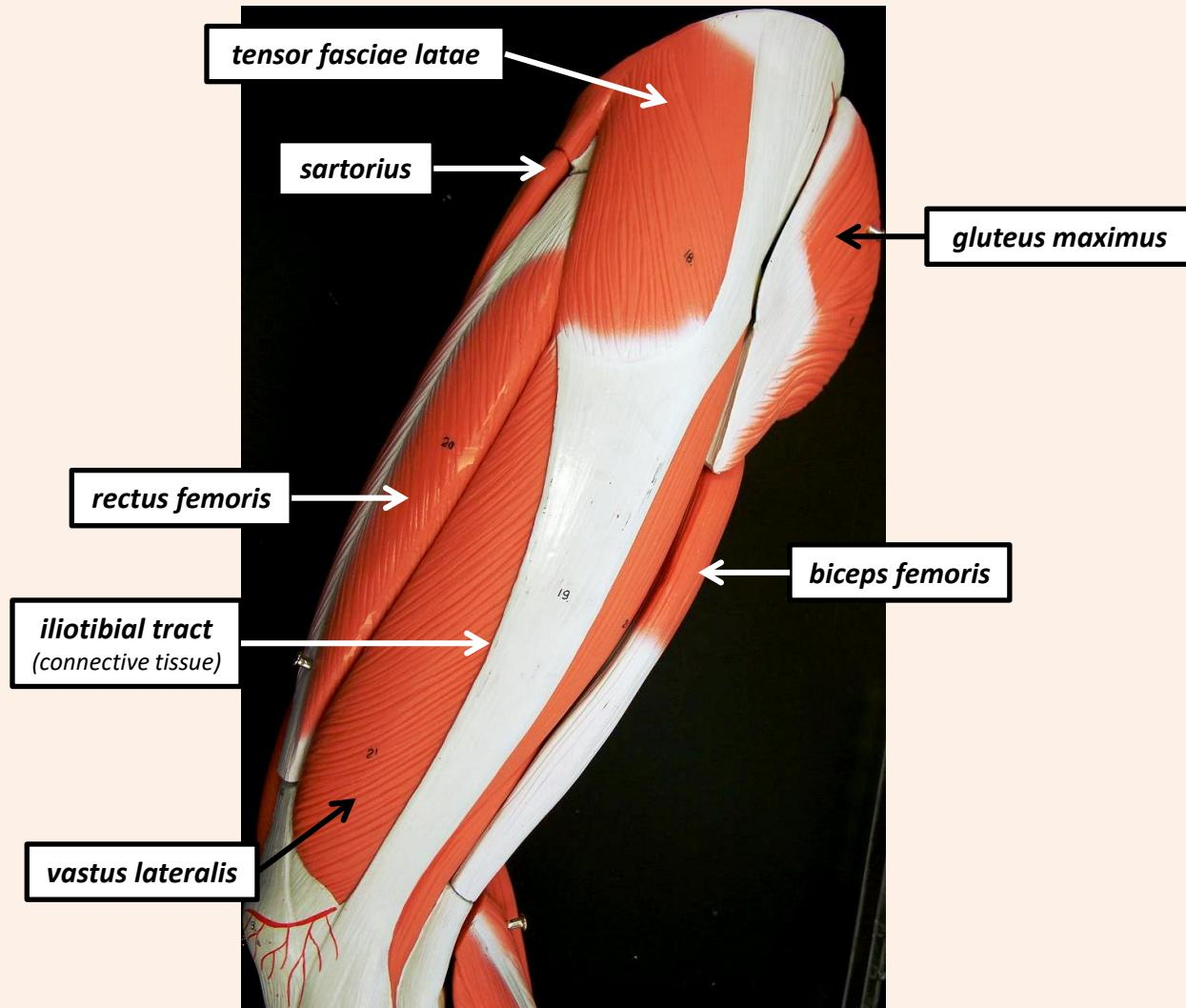

Skeletal Muscles of Lower Extremities

Posterior view of upper left leg model shown



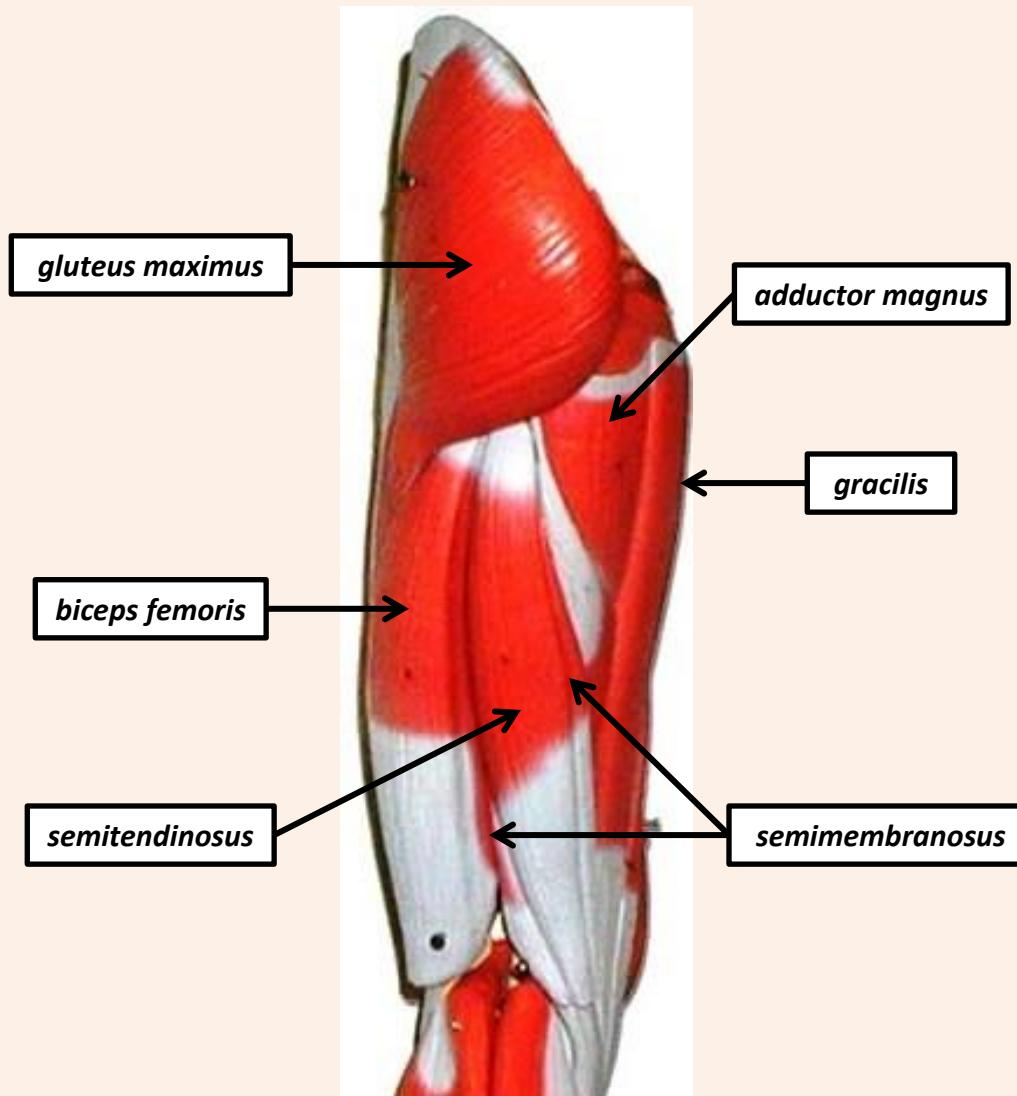

Skeletal Muscles of Lower Extremities

Posterior view of upper & lower left leg model shown



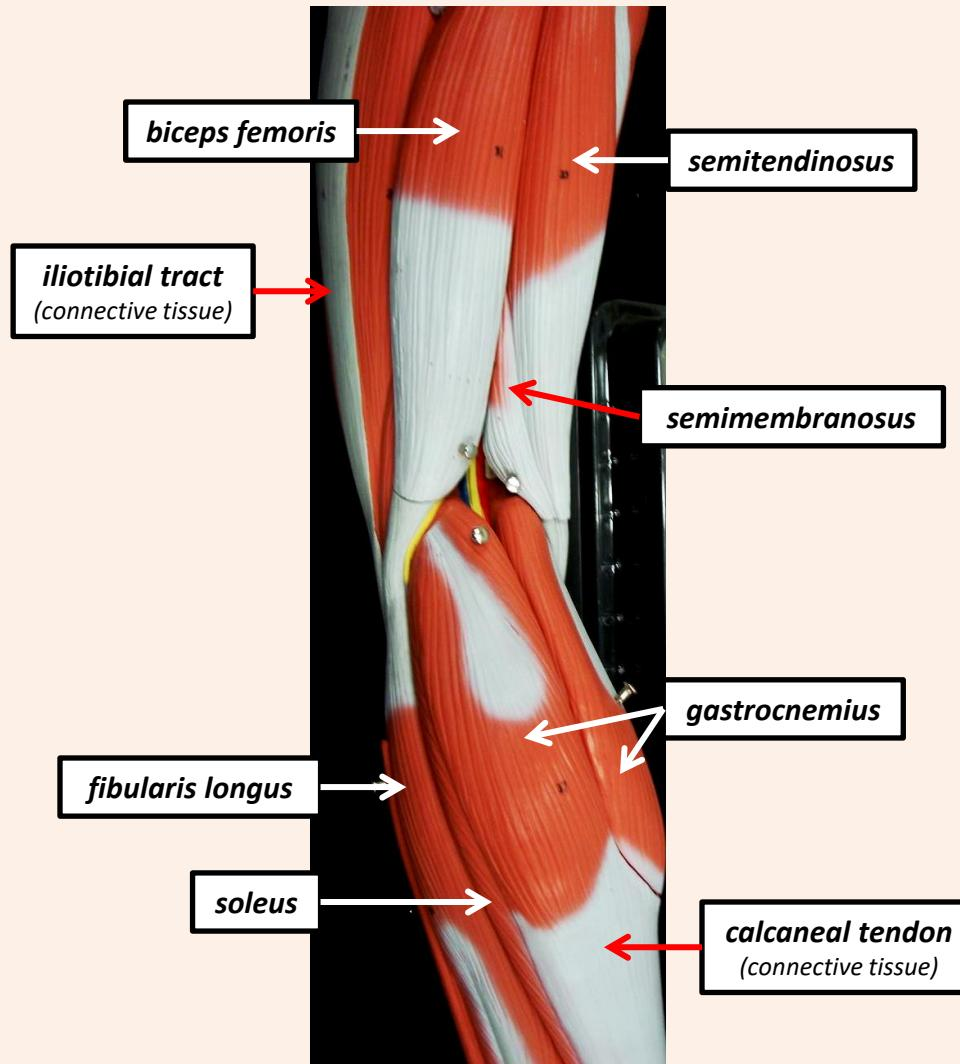

Skeletal Muscles of Lower Extremities

Anterior view (right) & posterior view (left) of lower left leg model shown



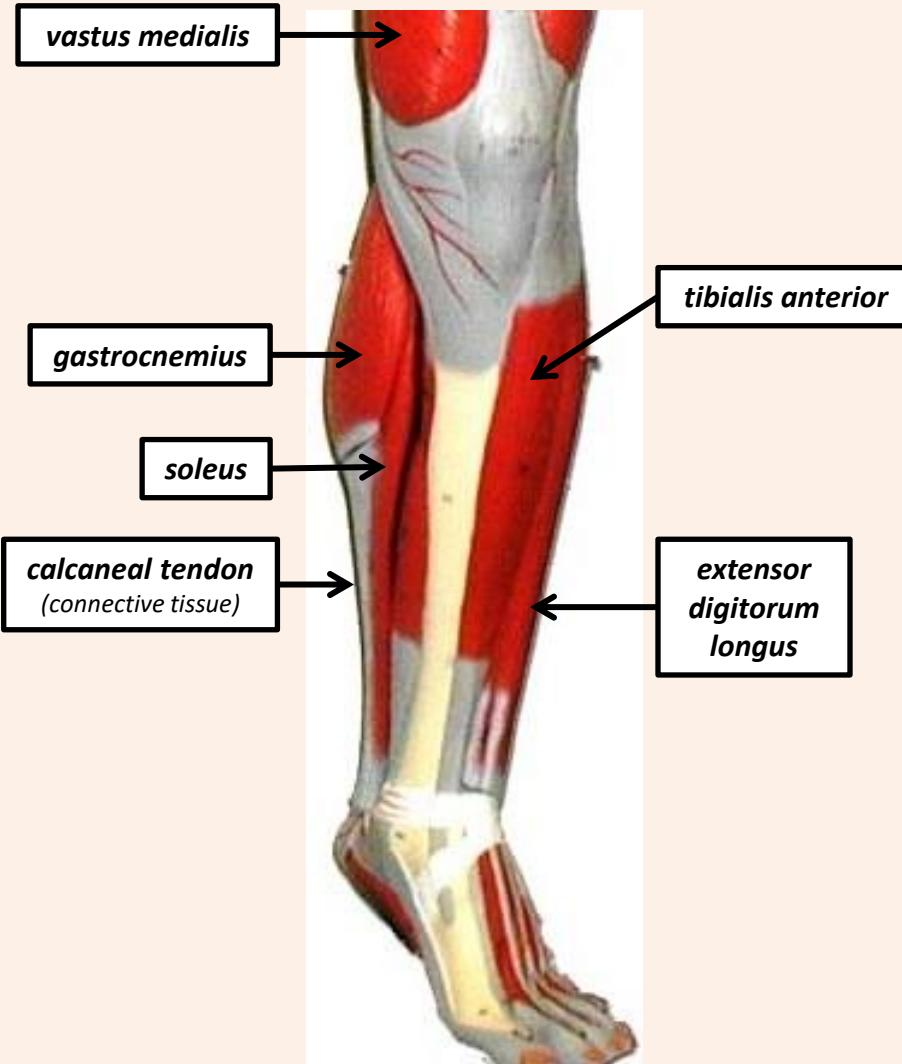

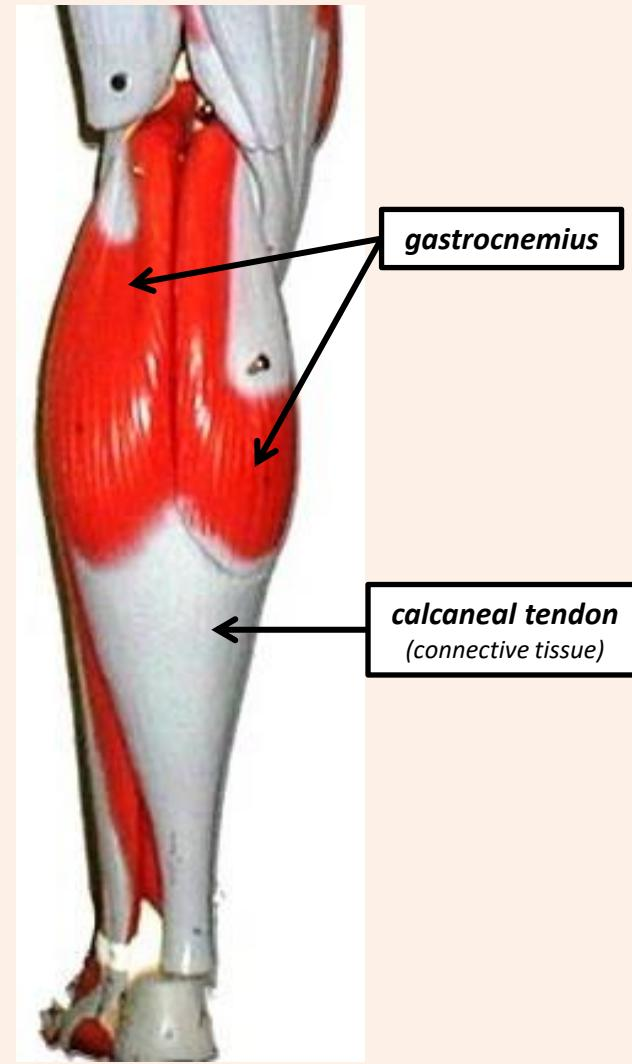

Skeletal Muscles of Lower Extremities

Medial view (right) & lateral view (left) of lower left leg model shown



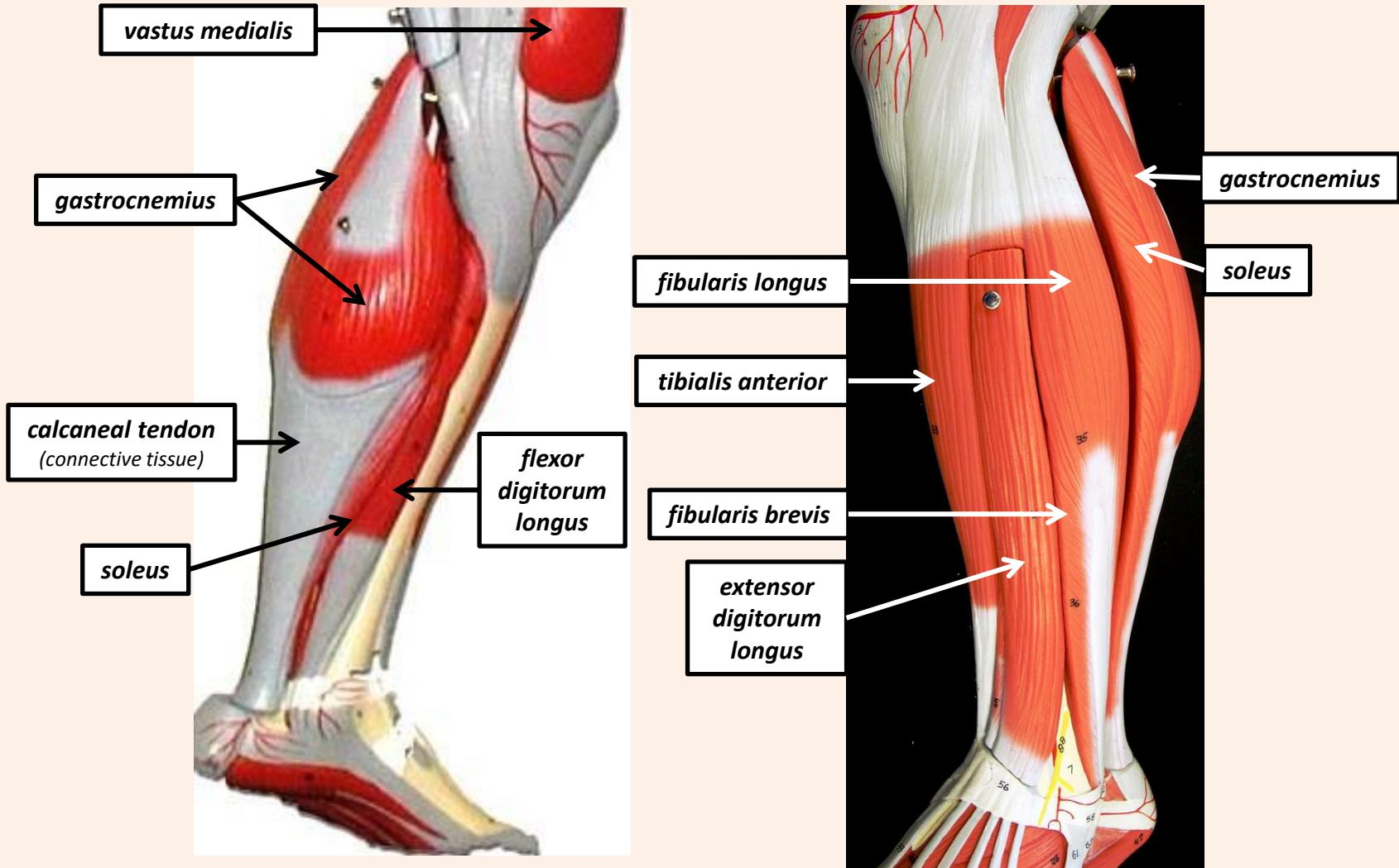

Skeletal Muscles of Lower Extremities

Posterior view of lower left leg model shown



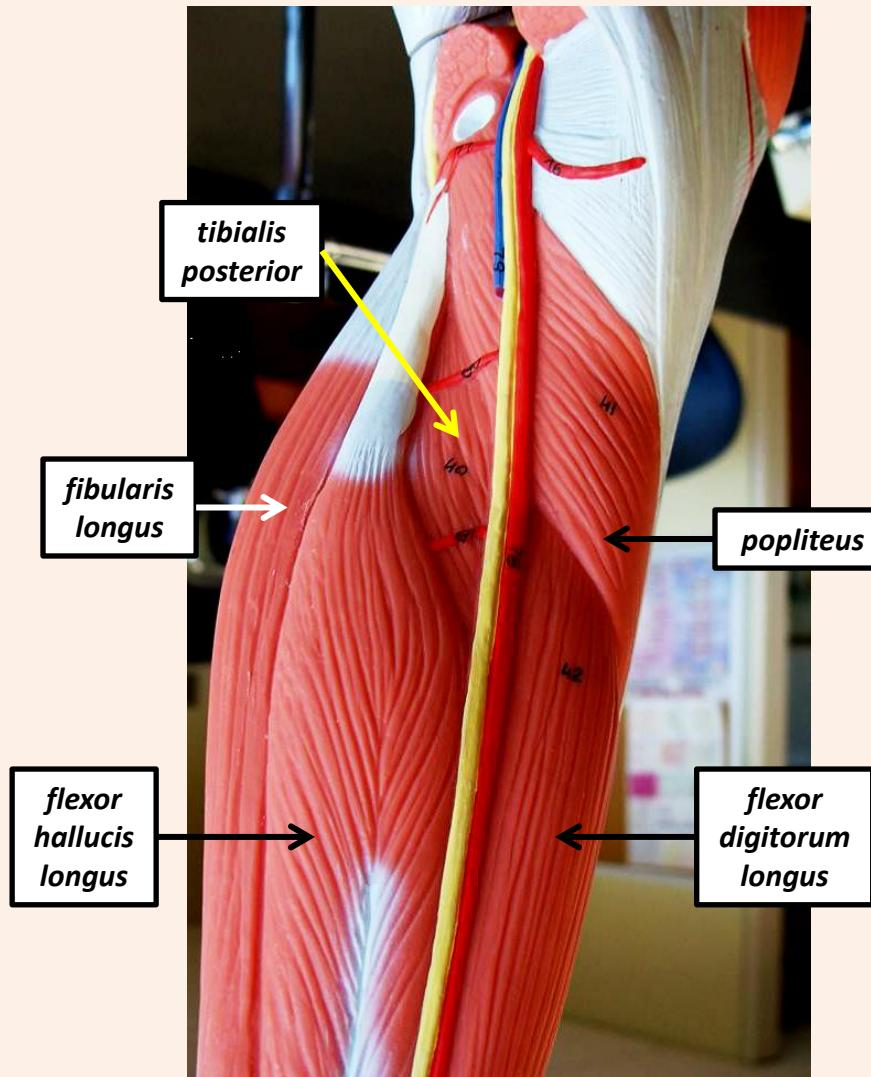

Skeletal Muscles of Lower Extremities

Inferior view of left foot model shown

